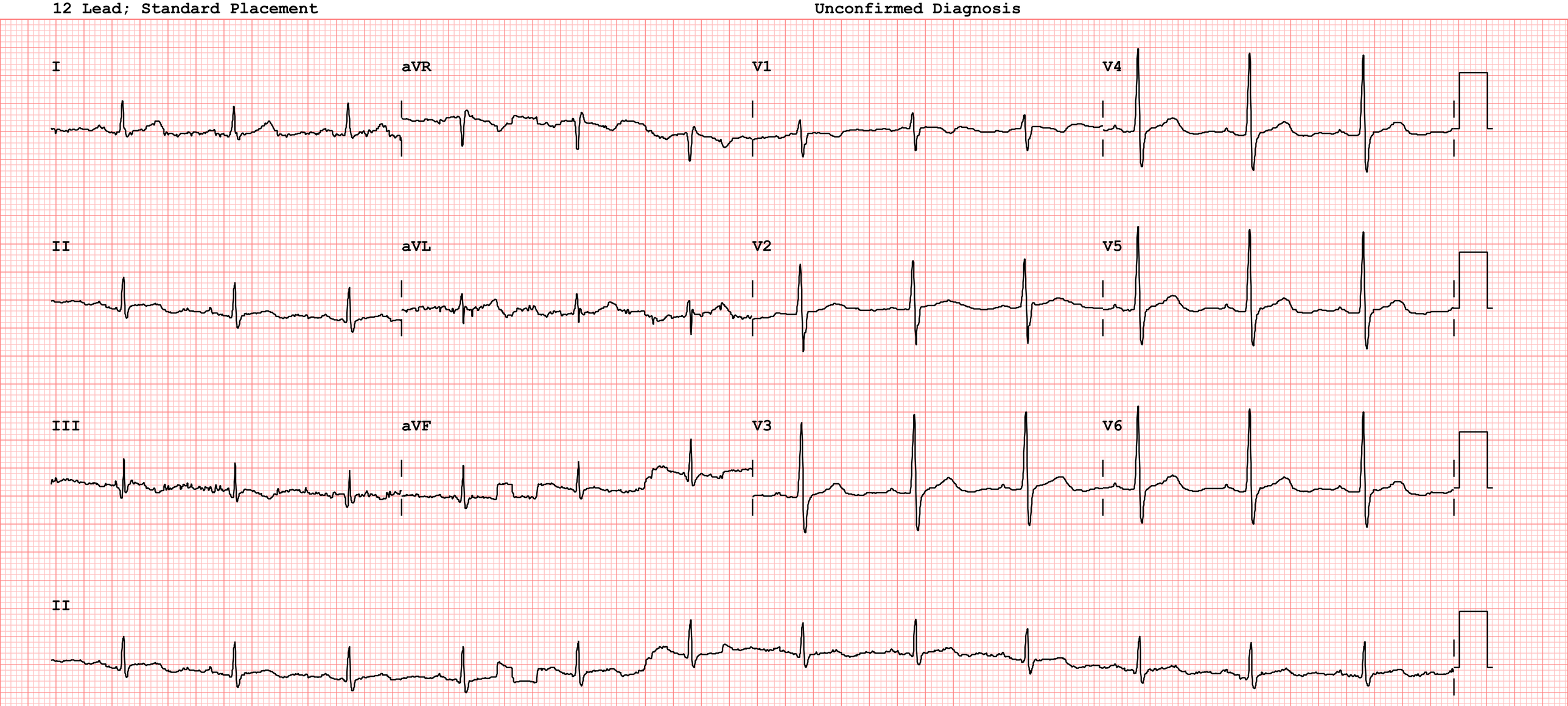
POTHARABOINA SAI 15/04/2022 10:50:19

41 Years Male SRINIVASA HEART CENTRE,HNK,WGL.

Rate	75	. SINUS RHYTHM	normal P axis, V-rate 50- 99
RR	800	. ABNORMAL R-WAVE PROGRESSION, EARLY TRANSITION	QRS area>0 in V2
PR	184	. PROBABLE INFERIOR INFARCT, AGE INDETERMINATE	Q>35mS, T neg, II III aVF
QRSD	93		
QT	385		
QTcB	430		
QTcF	415		
--AXIS--			
P	24		
QRS	-2		
T	-10		

- ABNORMAL ECG -

12 Lead; Standard Placement Unconfirmed Diagnosis



Device: Speed: 25 mm/sec Limb: 10 mm/mV Chest: 10.0 mm/mV F 60~ 0.15-150 Hz 100B CL P?